

# Secondary Syphilis

1. Secondary annular rash (Nickel & Dime lesions)
2. Secondary Palmar Rash
3. Secondary Plantar Rash

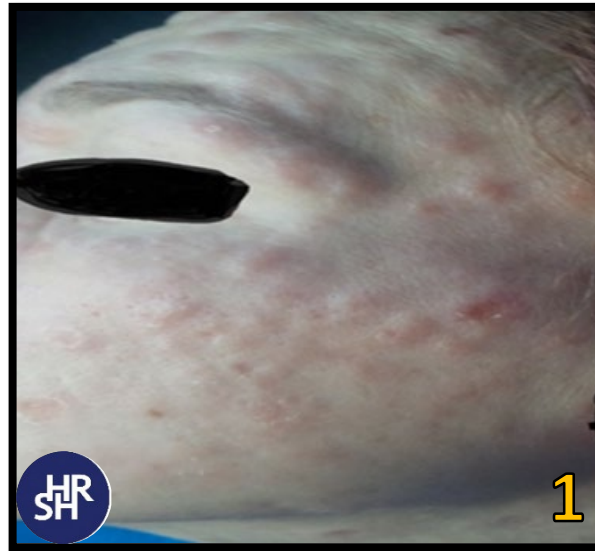

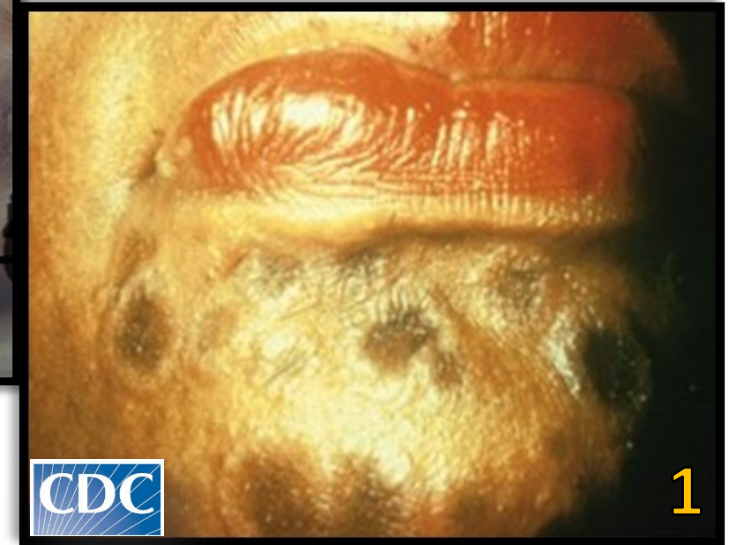

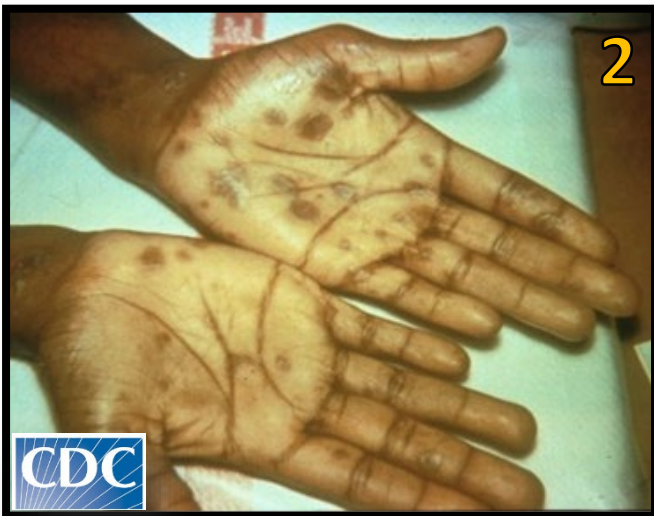

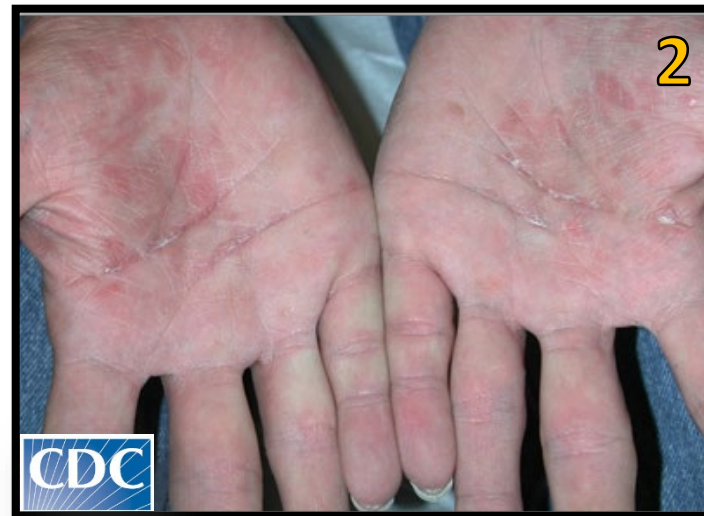

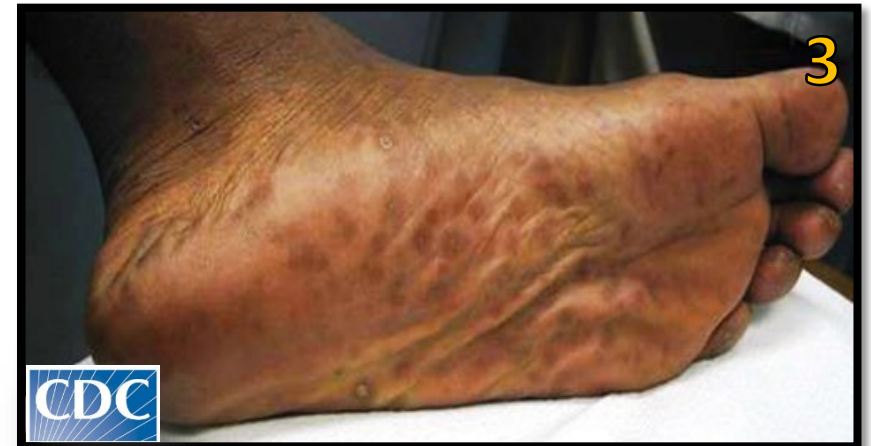

# Secondary Syphilis

## Body Rash

- Can be macular, papular, squamous, pustular or a combination.
- Rash will be bilateral.

1. Maculopapular Rash
2. Generalized Rash
3. Macular Rash





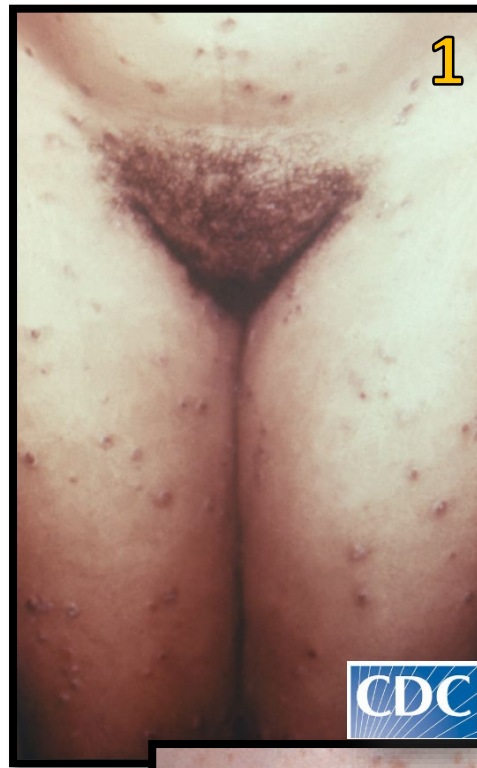

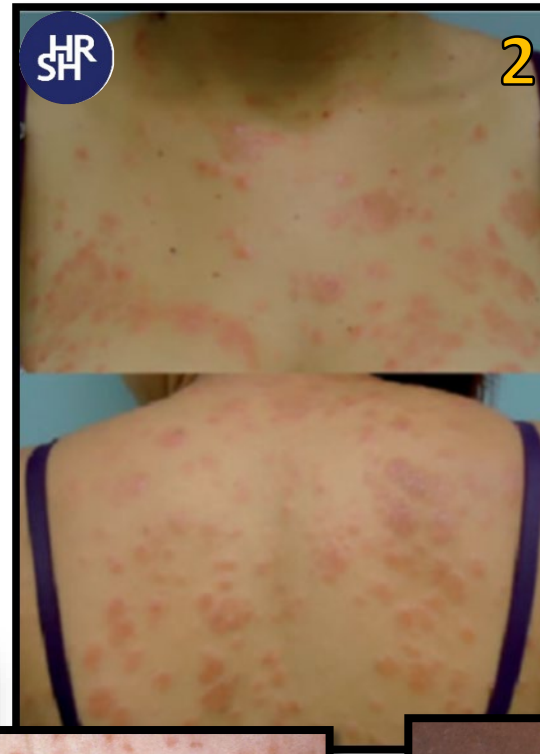

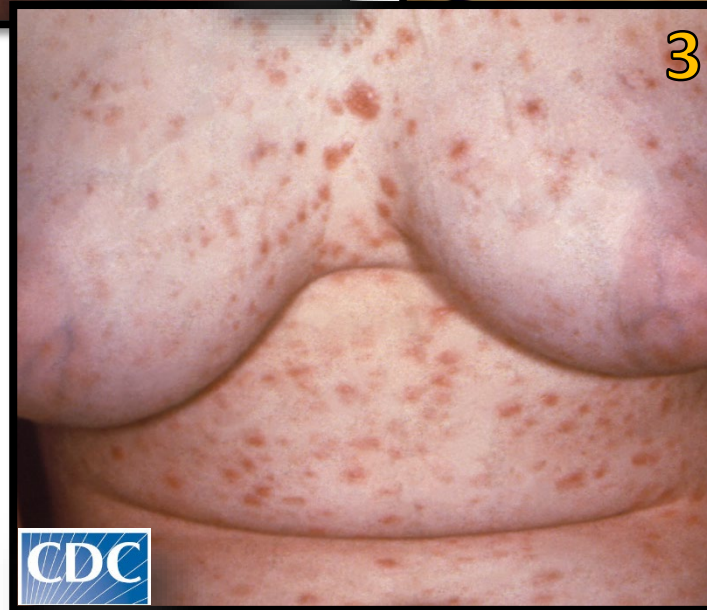

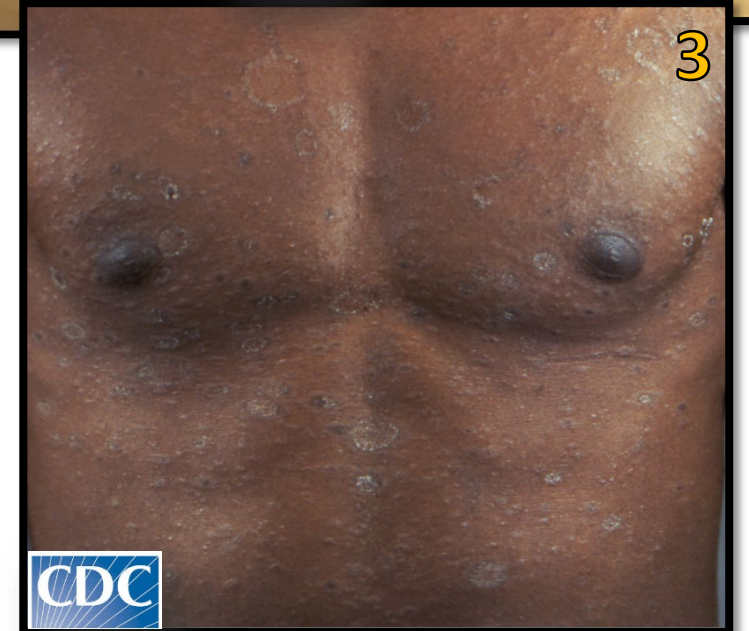

# Secondary Syphilis

## Body Rash

- Can be macular, papular, squamous, or a combination.
  - Rash will be bilateral.

1. Papular Rash
2. Macular  
Papulosquamous  
Rash
3. Papulosquamous  
Body Rash





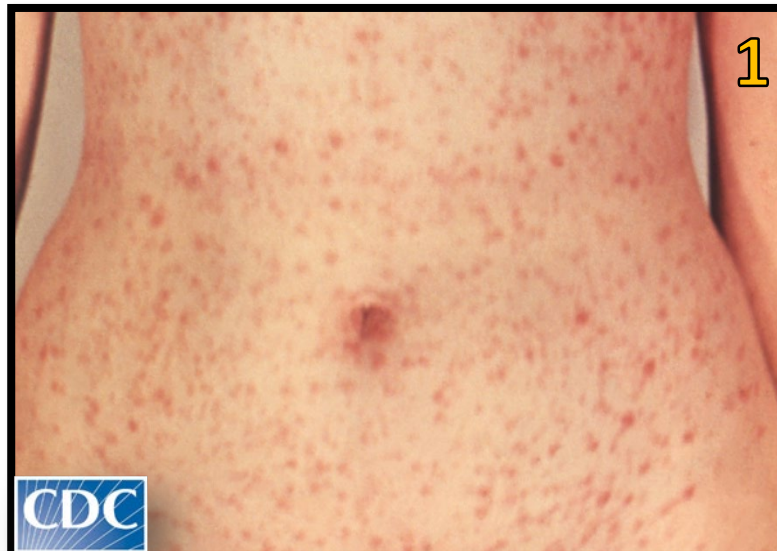

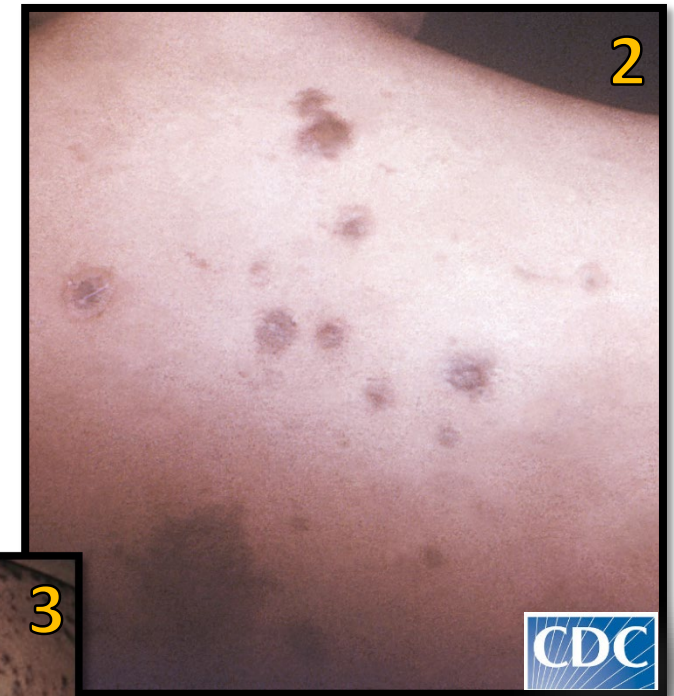

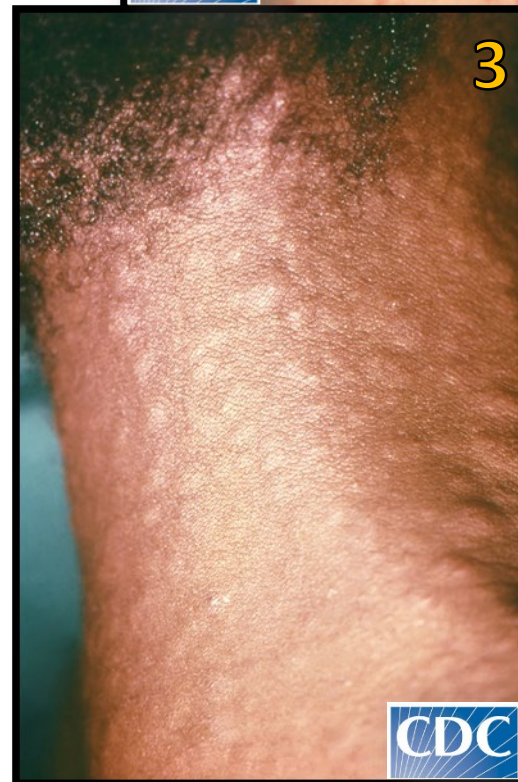

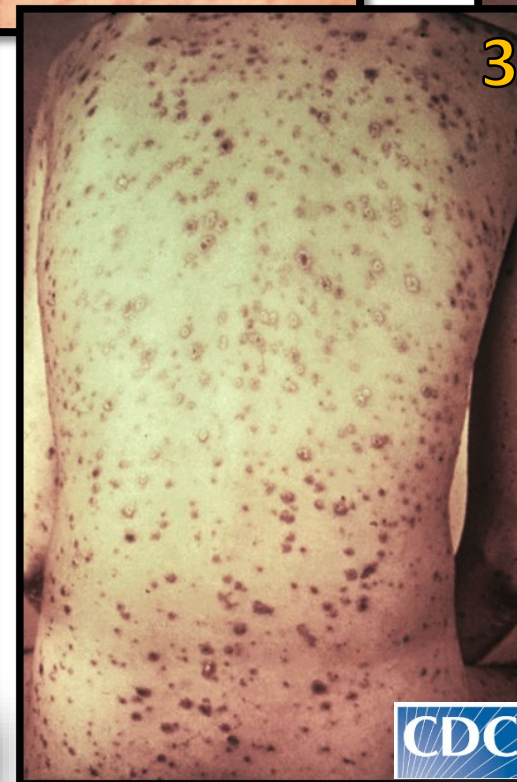

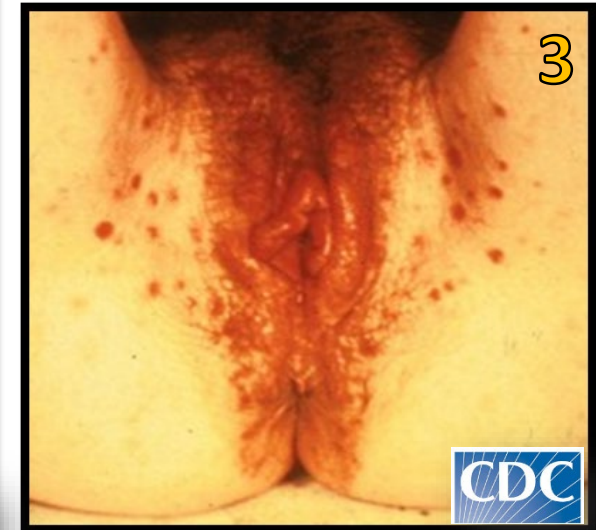

# Secondary Syphilis

## Condylomata Lata

- Lesions are full of spirochetes
- Highly infectious

### 1. Genital C. Lata

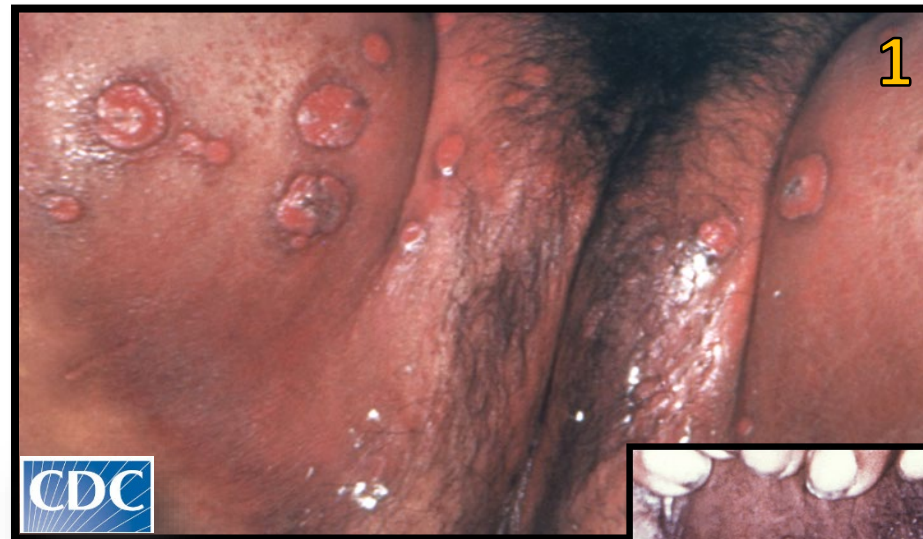

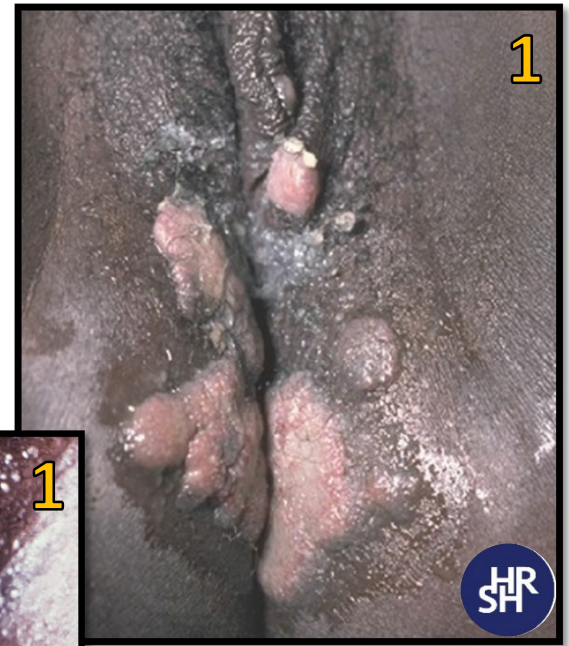

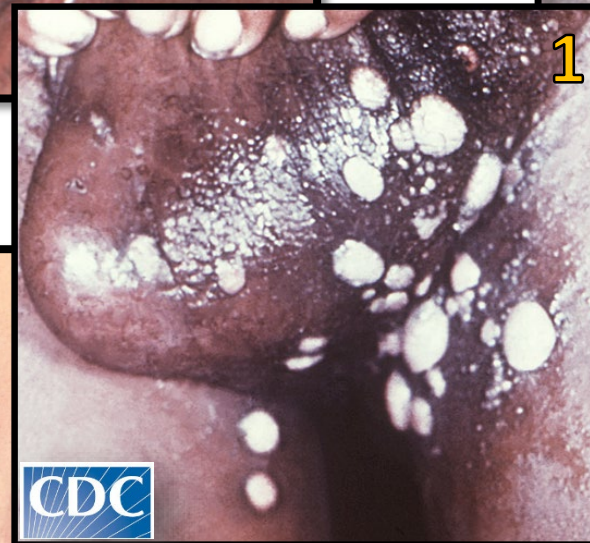

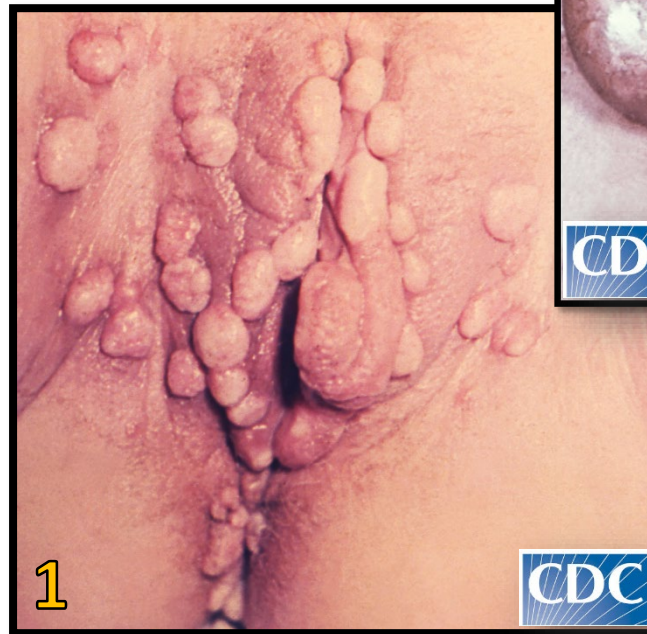

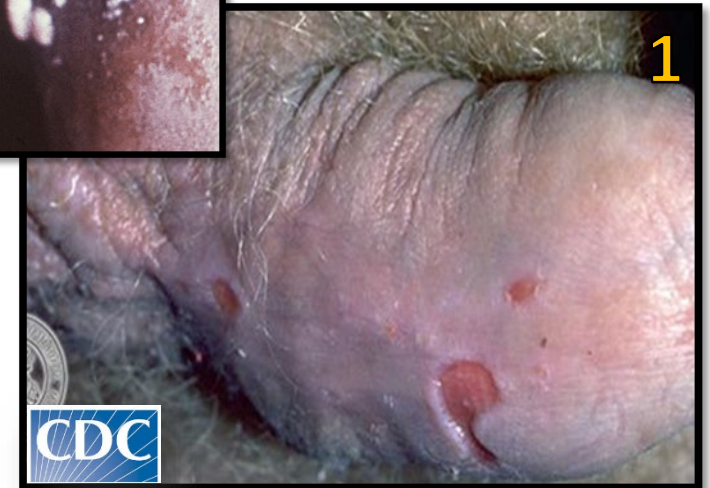

# Secondary Syphilis

## Condylomata Lata

- Lesions are full of spirochetes
- Highly infectious

1. Umbilicus C. Lata
2. Armpit C. Lata
3. Breast C. Lata
4. Nasal C. Lata





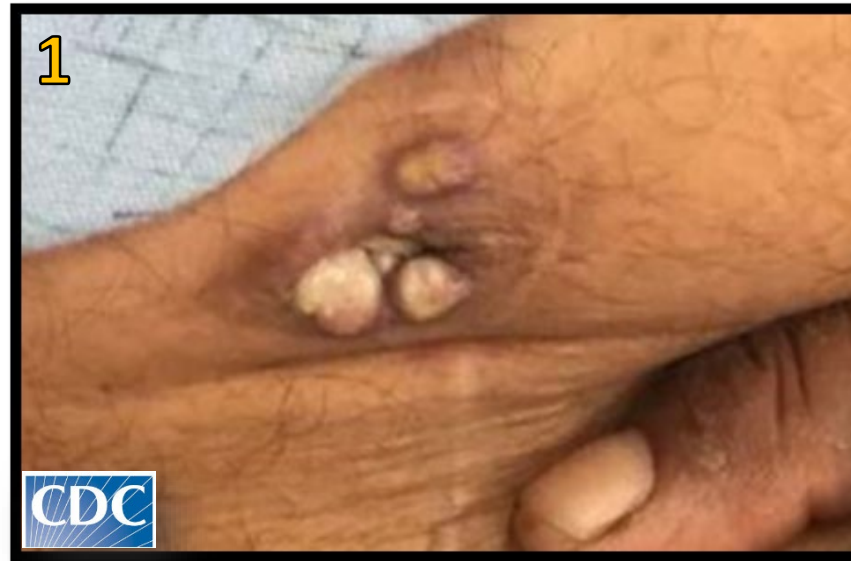

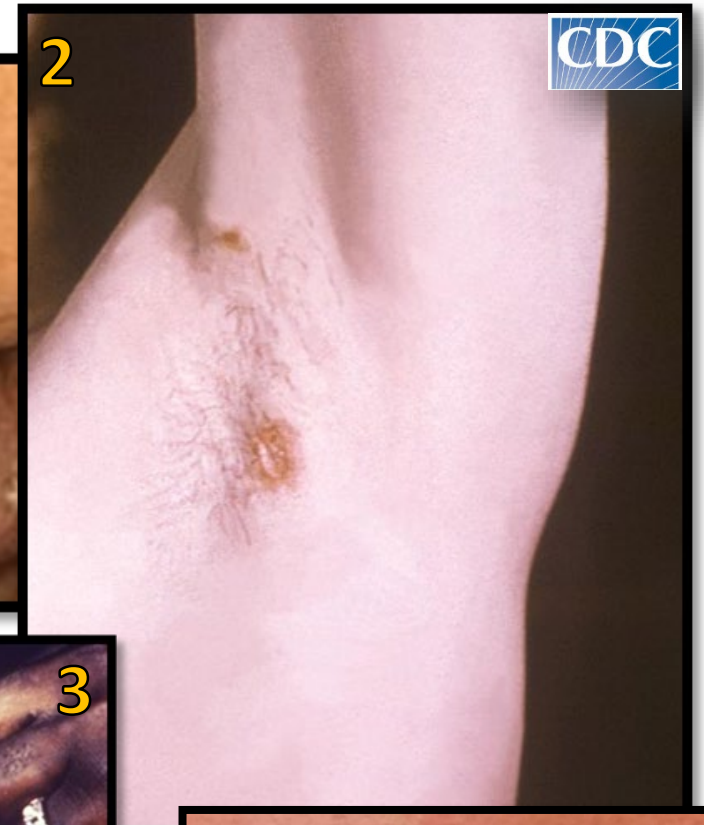

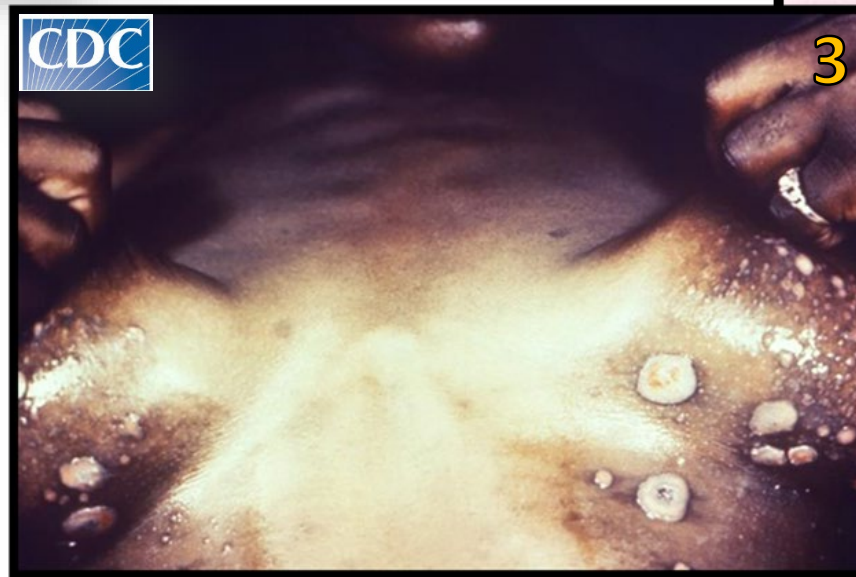

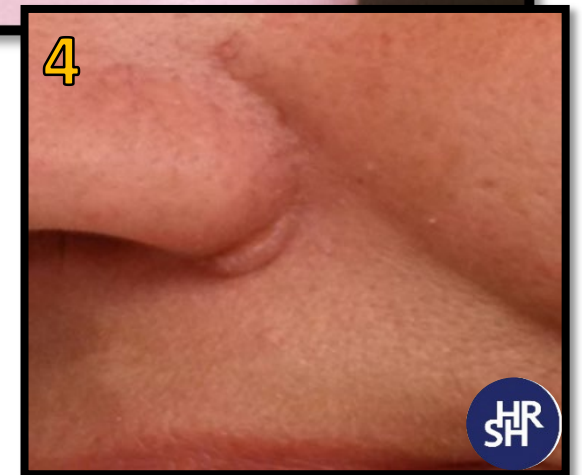

# Secondary Syphilis

## Mucous Patch

1. Oral Mucous Patch
2. Genital Mucous Patch





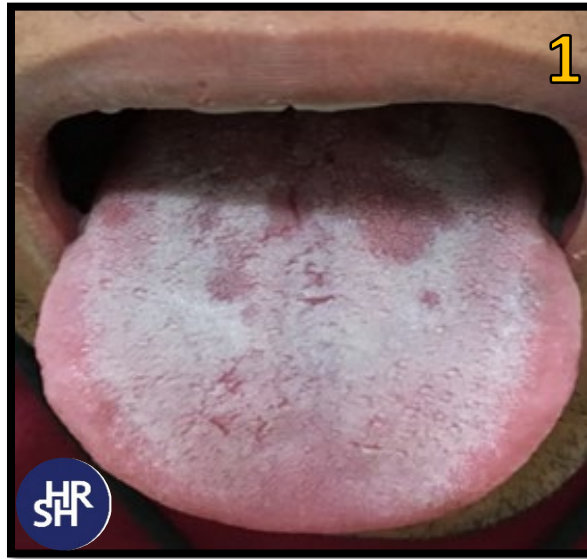

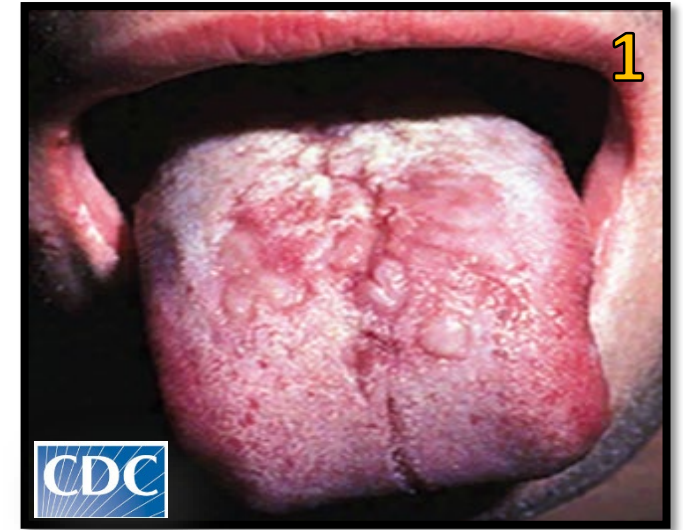

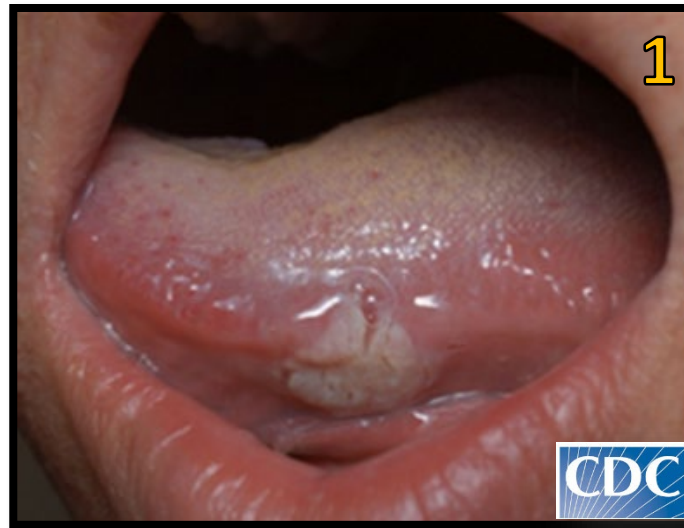

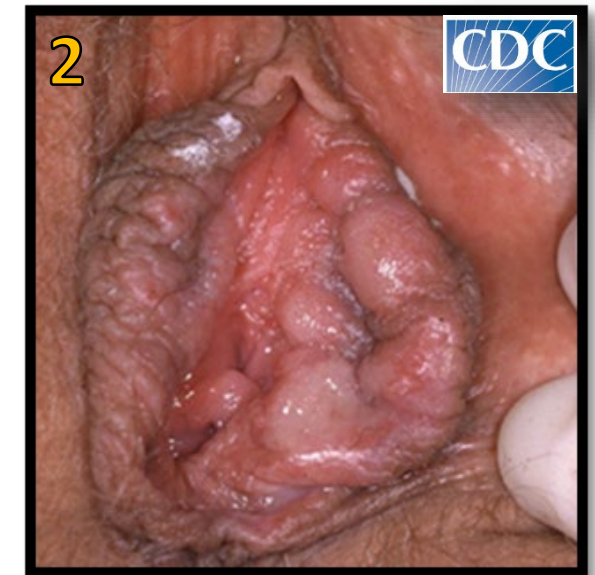

# Secondary Syphilis

## Alopecia or Patchy Hair Loss

1. Head
2. Eyebrows
3. Facial

